



## Contents

Vol. 2, No. 4 (April 2011)

### Cover Figure

---

Photograph showing the right ring finger macroductyly. The normal left hand is shown for comparison. (Page 6)

### Clinical Series

---

- 1 Ageusia following cobra envenomation: Myth and fact on venom sucking  
*Kumaran SS, Manikam R, Balamurgan N, Thirumalaikolundusubramanian P, Sivakumar G, Mohamad N*

### Case Reports

---

- 6 Macroductyly of the right ring finger due to macrodystrophia lipomatosa: Pathologic and imaging characteristics  
*Mantadakis E, Deftereos S, Sivridis E, Michailidis L, Chatzimichael A, Prassopoulos P*
- 11 Endoscopic laser lithotripsy for gallstone large bowel obstruction  
*Alkhusheh M, Tonsi AF, Reiss S, Owen E RTC, Reddy K*
- 15 Complete atrioventricular block during central venous catheter placement with pre-existing left bundle branch block: Preparedness guidelines  
*Jain SKA, Subhas G, Darda S, David S*
- 19 Hashimoto's encephalopathy in the setting of subclinical hypothyroidism  
*Bota VM, Corrigan DF*

### Cover Figure:



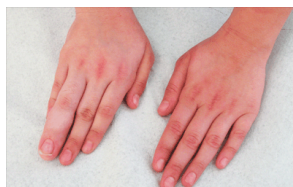

### All Articles:



### SUBMISSION INSTRUCTIONS

All manuscripts, including illustrations, should be submitted at: [www.ijcasereportsandimages.com/submit](http://www.ijcasereportsandimages.com/submit) or email to: [submit@ijcasereportsandimages.com](mailto:submit@ijcasereportsandimages.com)

Author Guidelines: [www.ijcasereportsandimages.com/submit/instructions-for-authors.php](http://www.ijcasereportsandimages.com/submit/instructions-for-authors.php)

For any questions contact the Editorial Office via e-mail at: [info@ijcasereportsandimages.com](mailto:info@ijcasereportsandimages.com) or Fax: 1-773-409-5040